Maxillofacial Radiology 204

SADJ October 2022, Vol. 77 No.9 p574 - p575

Z Yakoob¹

CASE

Below are four patients that presented to our facility for dental treatment. In all four patients, Taurodontism of varying degrees was noted as incidental findings.

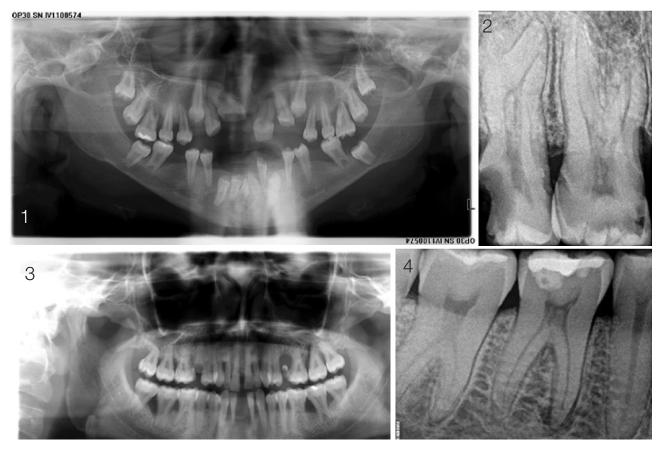

INTERPRETATION

Taurodontism is characterised by an altered internal dental pulp morphology that results in an elongated pulp chamber of varying degrees¹ with a more rectangular-shaped pulp chamber.² As this phenomenon affects the root and pulp morphology and not the crown, radiographs play an importance in the identification thereof. Taurodontism can occur unilaterally or bilaterally and often involves

Author affiliations:

 Z Yakoob: BChD, PDD (Maxillofacial and Oral Radiology), MSc (Maxillofacial and Oral Radiology), PGDip General Management (GIBS Pret). Department of Maxillofacial Pathology, School of Dentistry, University of Pretoria. ORCID: 0000-0003-1966-5574.

Corresponding author:

Z Yakoob

Department of Oral and Maxillofacial Pathology, University of Pretoria. E-mail: zarah.yakoob@up.ac.za

the permanent teeth more than the primary teeth. ³ As the vast majority of associated diseases are related to ectoderm development, one can assume that Taurodontism is a manifestation of the disorder of ectoderm development.² Taurodontism can be classified into three broad types using a Taurodont Index which measures the distance from the roof of the pulp chamber to the apex of the tooth.¹ The three types are hypo-, meso- and hyper-taurodont, with hypotautodont the mildest form and hypertaurodont the most severe form. In mesotaurodontism, the pulp chamber is moderately enlarged resulting in shorter roots, but the roots still remain separated from each other.³ Image 4 displays tooth 47 with a moderate form of pulpal enlargement and can therefore be classified as a mesotaurodont tooth. In hypertaurodontism, the pulp chamber enlargement reaches the apical area of the root. Images 1 (the posterior molar teeth), 2 and 3 (the posterior molar teeth) are examples of hypertaurodontism. The prevalence of Taurodontism ranges amongst different population groups, with some studies reporting



A NEW FORMULATION DESIGNED FOR SPECIALIZED ENAMEL PROTECTION

GlaxSmithKline Consumer Healthcare South Africa (Pty) Ltd. 57 Sloane Street, Bryanston, 2021. Reg. No.: 2014/173930/07. For any further information, including safety information, please contact the GSK Hotline on +27 11 745 6001 or 0800 118 274. Trademarks are owned by or licensed to GSK group of companies. Refer to carton for full use instructions. Promotion Number: PM-ZA-SEN0-21-00038.

RADIOLOGY CASE < 575

a prevelance of 46%.³ In recent years Taurodontism has been linked to a number of syndromes and conditions such as Down's syndrome, Tricho-dento-oseous syndrome, amelogenesis imperfecta and Klinefelter syndrome to name a few.^{2,3} Taurodontism has been considered a marker for other non-syndromic abnormalities such as cleft lip and palate.^{1,3} Clinically a taurodont tooth will appear sound, but due to the altered root and pulp morphology there are risks associated. In affected teeth challenges may arise particularly during pulp therapy and root canal treatment due to the increased bleeding in the enlarged pulp and altered root canal configuration. As Taurodontism may be an indication of an underlying, undiagnosed genetic condition, it is important for general dentists to detect affected teeth and be aware of this phenomenon.³

Authors declaration

Funding: This research did not receive any specific grant from funding agencies in the public, commercial, or not-for-profit sectors.

Conflict of Interest: The authors declare that they have no conflict of interest.

Ethics approval: This study was approved by the University of Pretoria, Faculty of Health Sciences Research Ethics Committee (Reference no.: 543/2022). All procedures followed the ethical standards of the Helsinki Declaration of 1975, as revised in 2008.

REFERENCES

- MacDonald D. Taurodontism. Vol. 36, Oral Radiology. Springer; 2020. p. 129–32.
- Da Y, Wang C, Zhang L, Wang F, Sun H, Ma X, et al. High prevalence of taurodontism in North China and its relevant factors: a retrospective cohort study. Oral Radiol [Internet]. 2022 Jun 30;30:1–9. Available from: https:// link.springer.com/10.1007/s11282-022-00630-1
- 3. Chetty M, Roomaney IA, Beighton P. Taurodontism in dental genetics. BDJ Open. 2021 Dec 1;7(1).

